The Swiss Patient

Swiss patient

Male, 1961

- 1 May 2026: Fatigue, headache, subfebrile temperatures, arthralgia
- 4 May 2026:
 - information by the tour organizer about suspicion of a hantavirus outbreak
 - Call with general practitioner – advice to consult USZ emergency room
 - Admission: 37.9°C, O₂ 97%, HR 104/min
- Diagnoses:
 - Arterial hypertension
 - Coronary sclerosis
 - Hypercholesterinaemia
 - Prostate Carcinoma



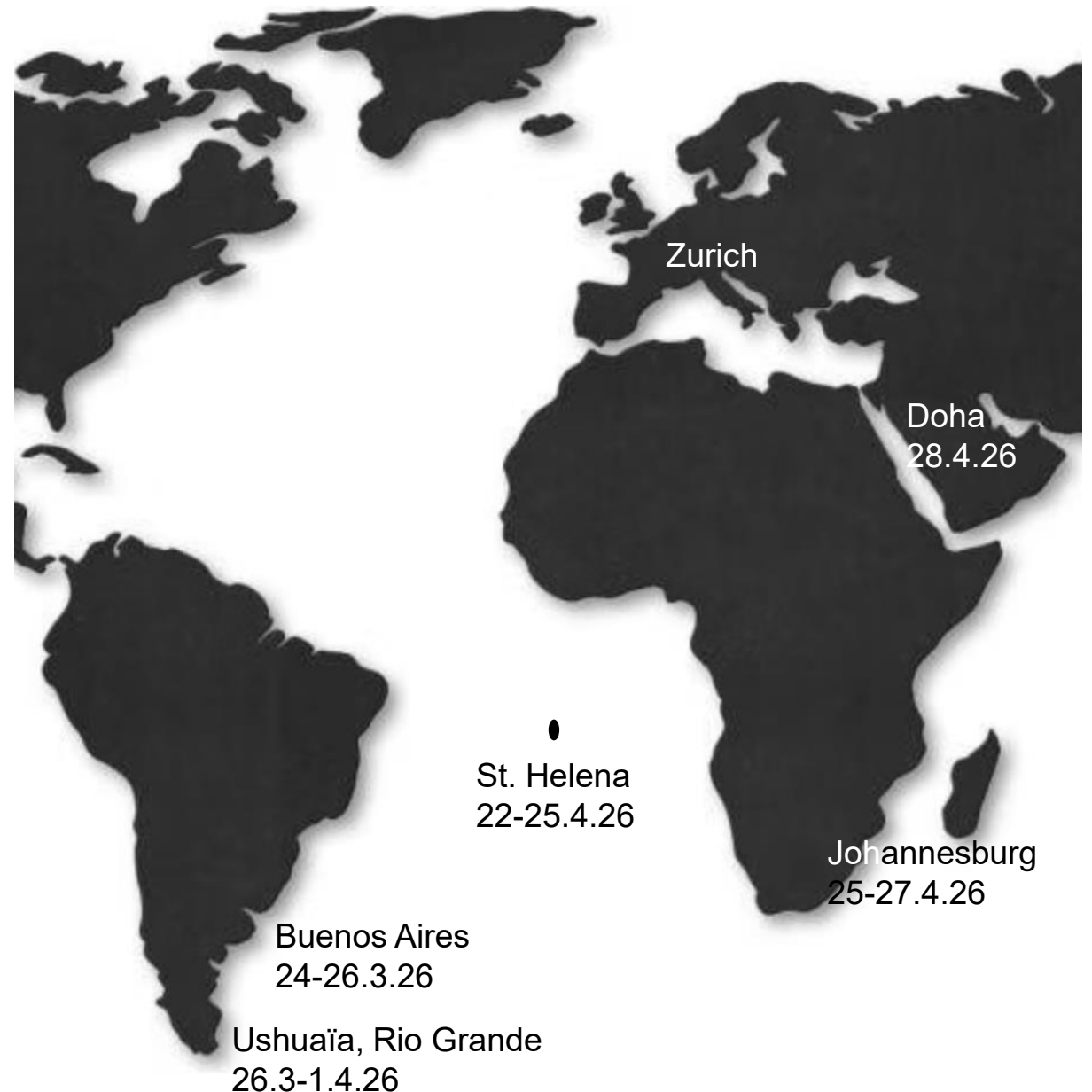

Vital parameters

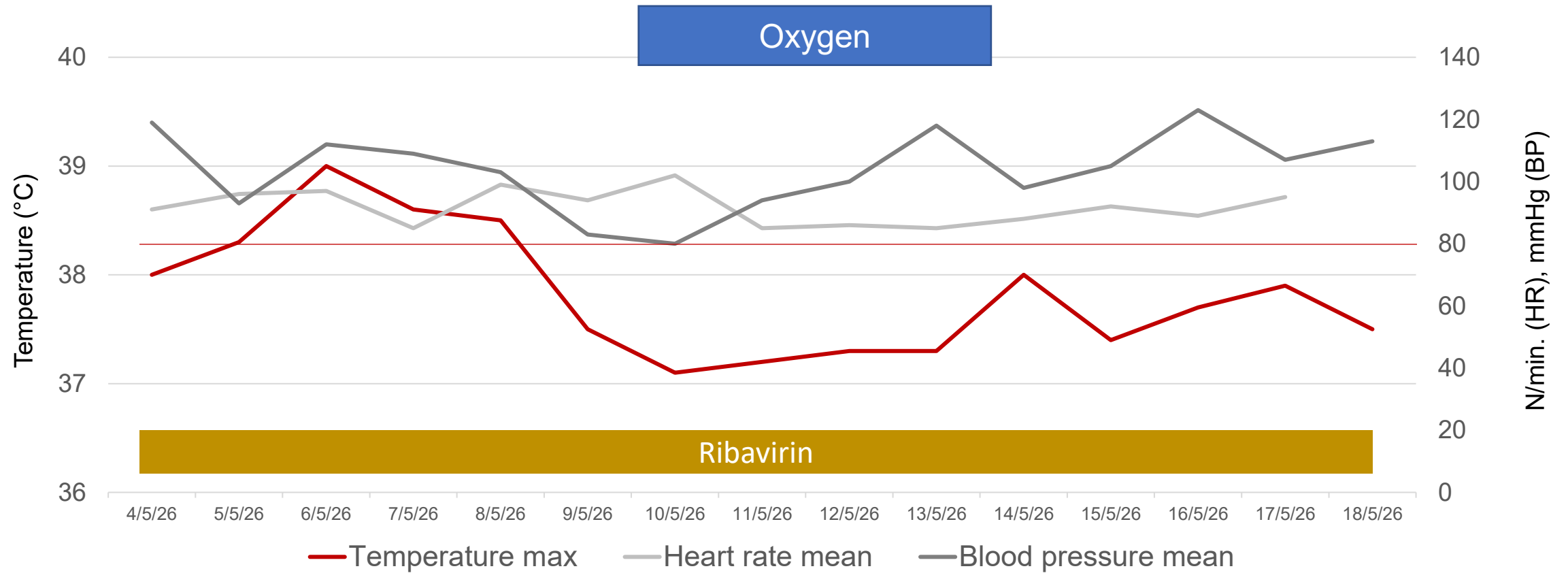

Prodromal phase

Acute phase

Convalescent phase

Inflammatory markers

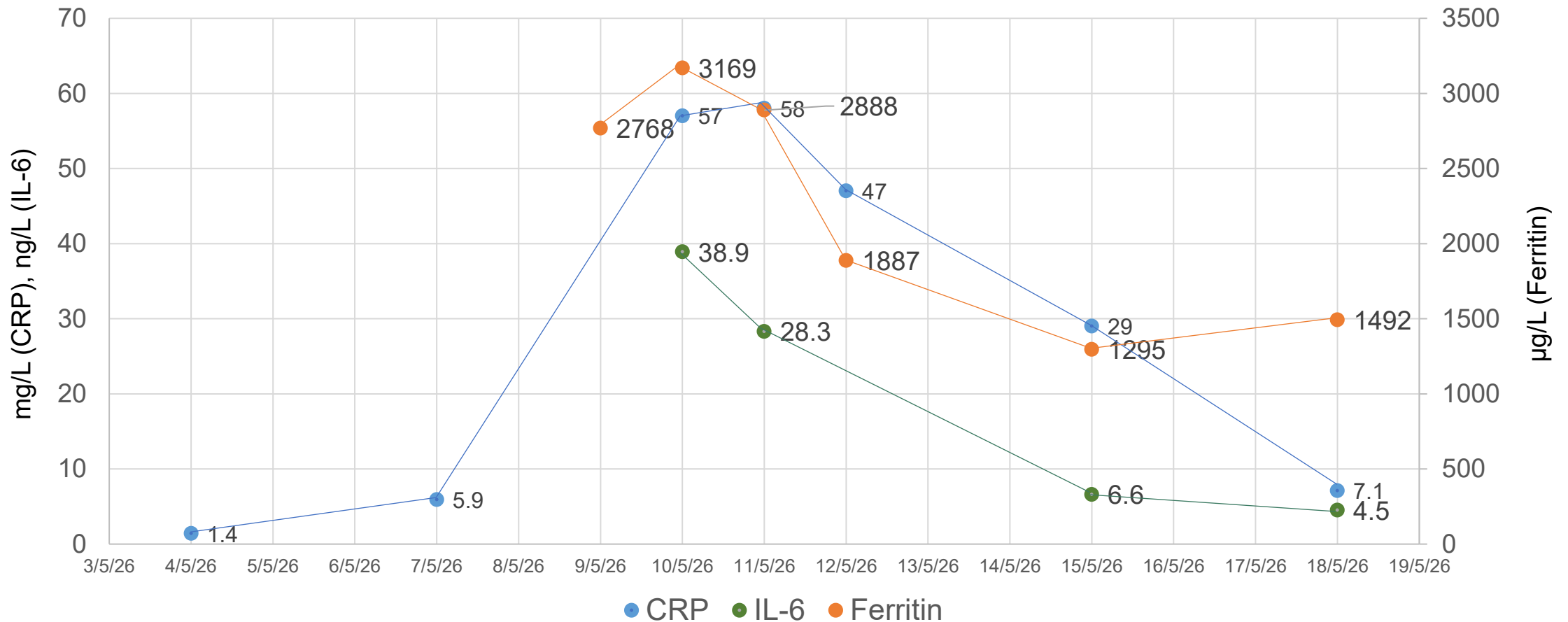

Prodromal phase

Acute phase

Convalescent phase

Haematology

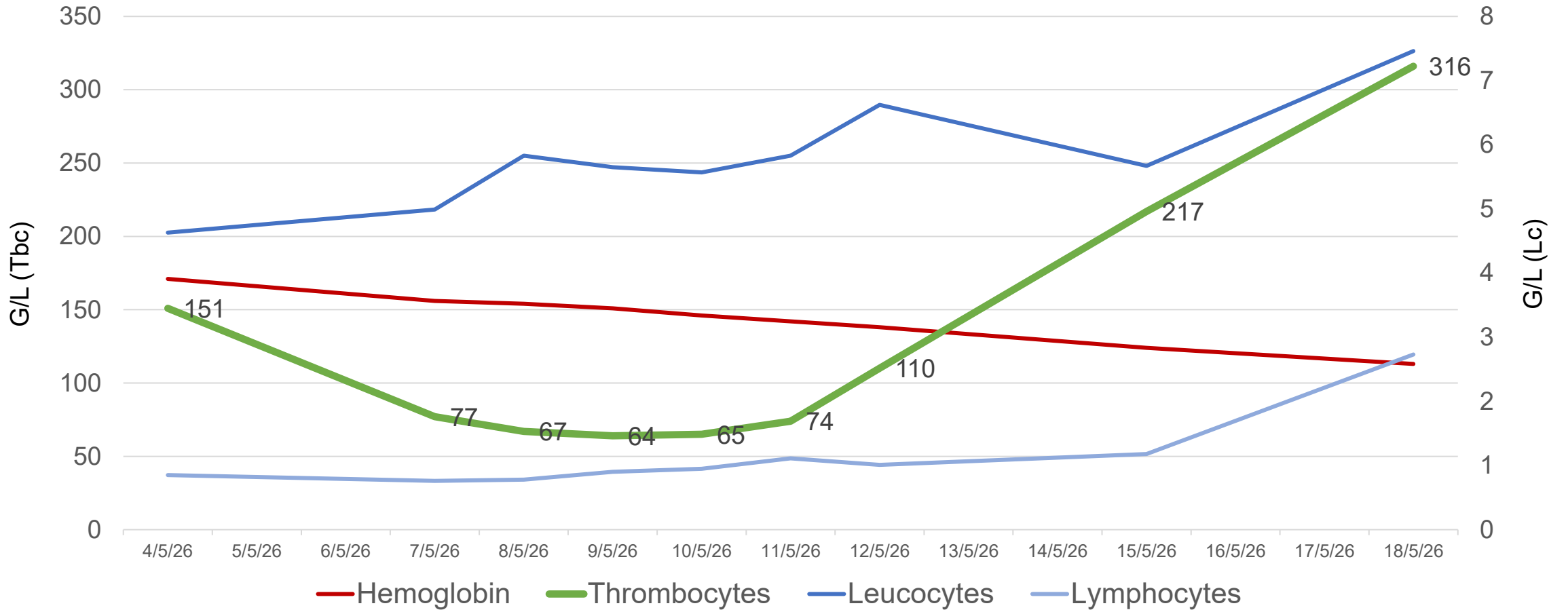

Prodromal phase

Acute phase

Convalescent phase

PCR-Dynamics (Ct-values)



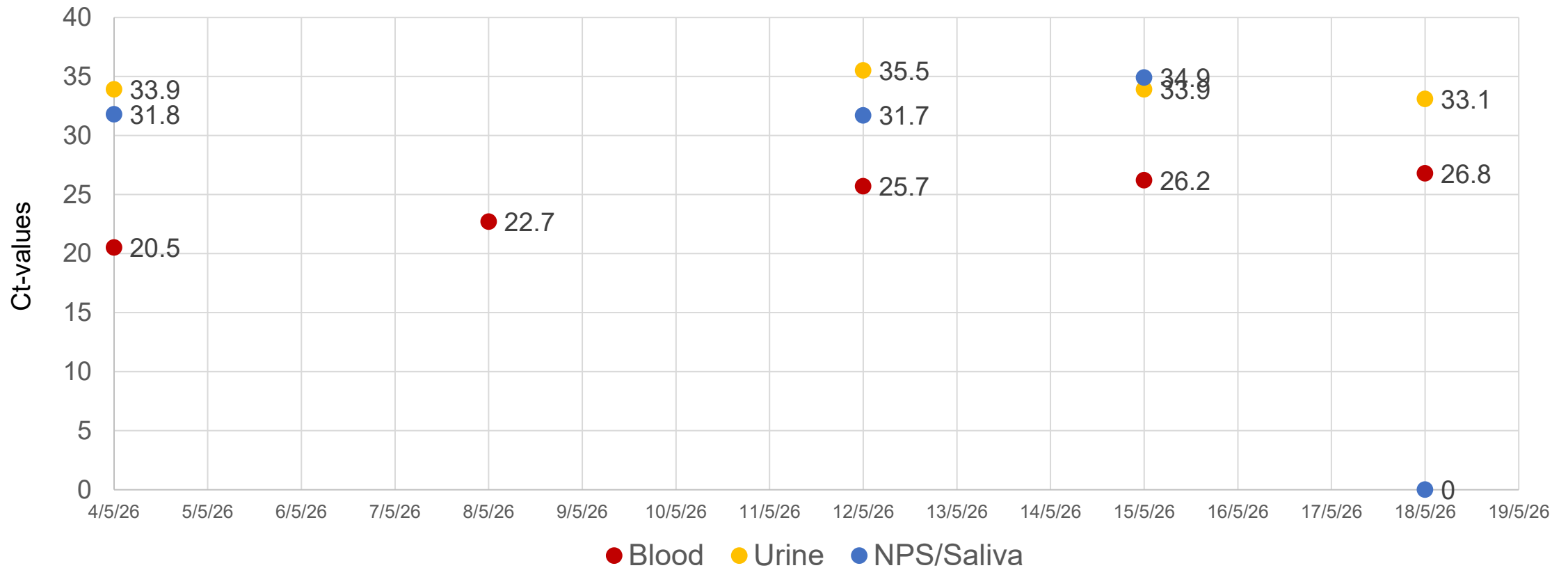

Prodromal phase

Acute phase

Convalescent phase

Thank you for your attention